## Male and Female Reproductive Systems



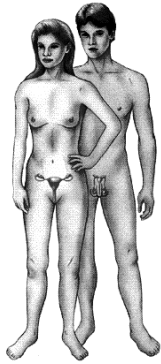

---

---

---

---

---

---

---

---

## Male Reproductive System



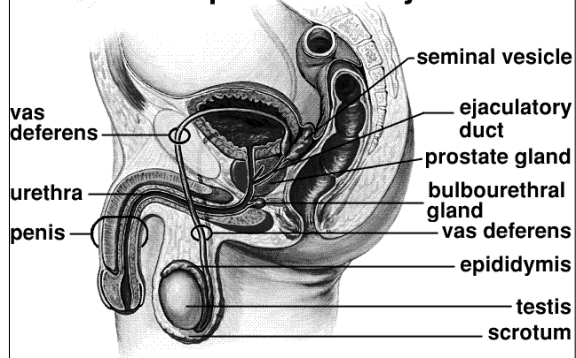

---

---

---

---

---

---

---

---

## Penis Anatomy



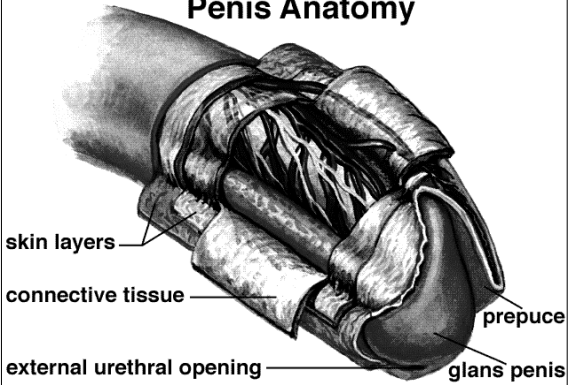

---

---

---

---

---

---

---

---




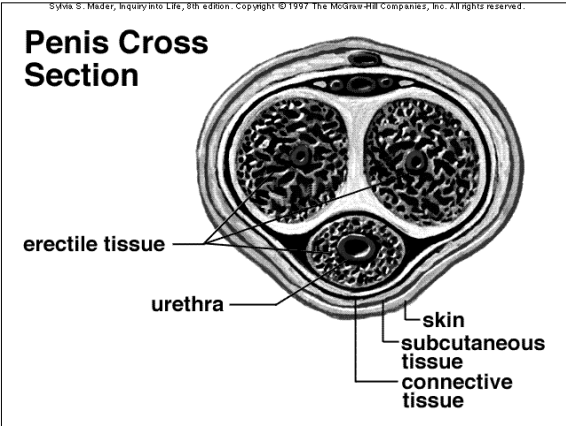

---



---



---



---



---



---



---




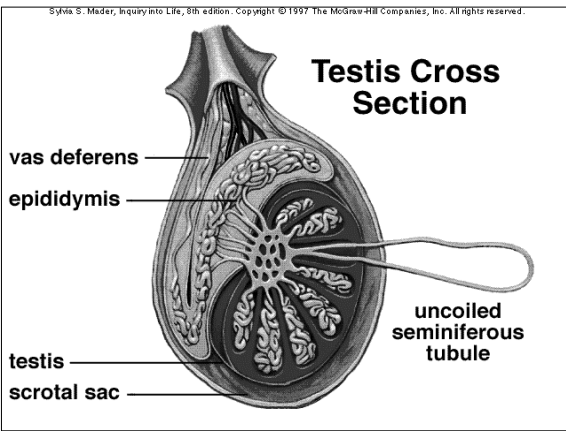

---



---



---



---



---



---



---




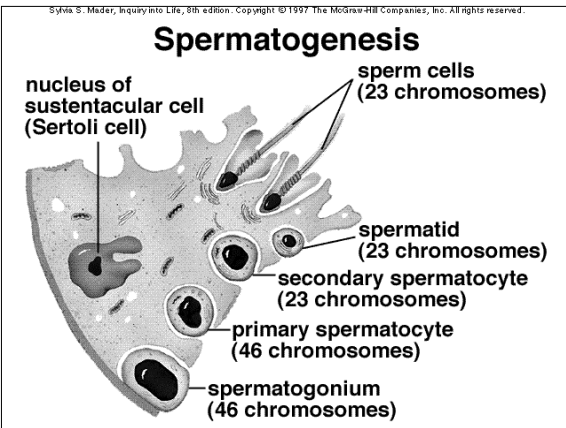

---



---



---



---



---



---



---




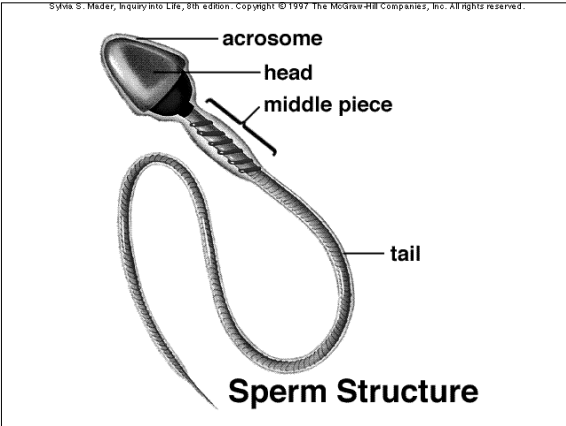

---

---

---

---

---

---

---

---




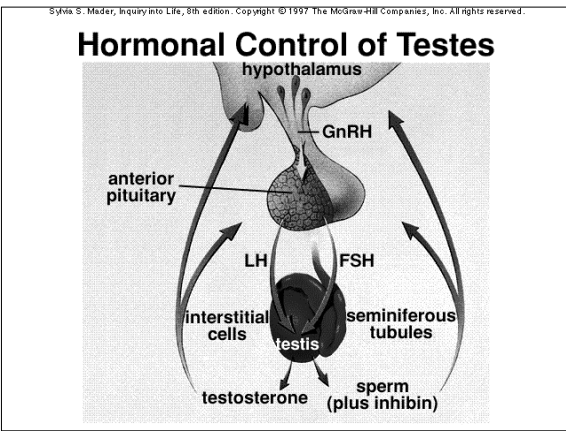

---

---

---

---

---

---

---

---




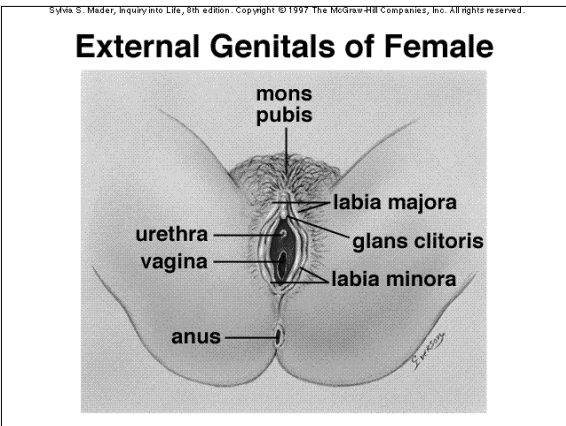

---

---

---

---

---

---

---

---

## Female Reproductive System



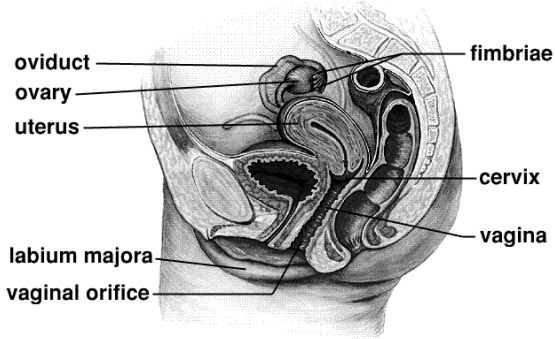

---

---

---

---

---

---

---

---

## Locations of Female Reproductive Organs



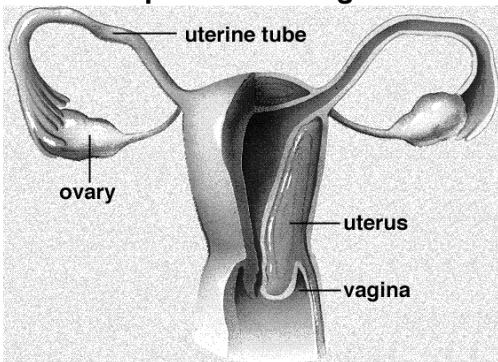

---

---

---

---

---

---

---

---

## Anatomy of Ovary and Follicle



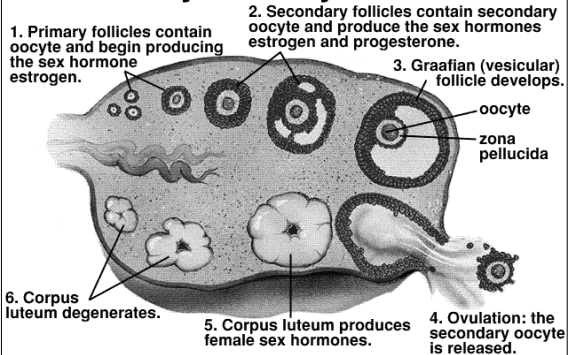

---

---

---

---

---

---

---

---




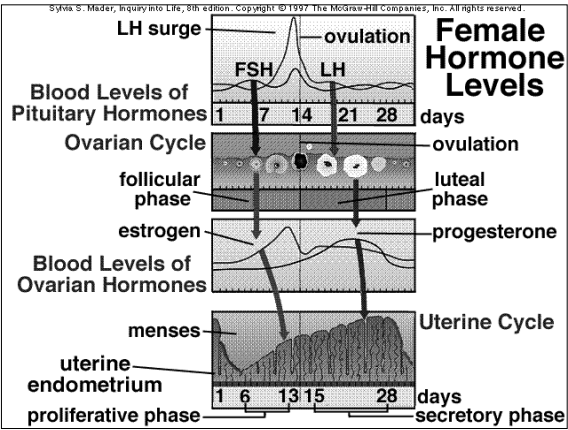

---

---

---

---

---

---

---

---

---

---




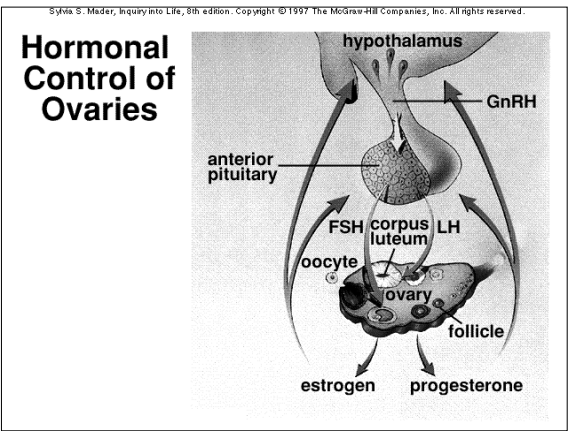

---

---

---

---

---

---

---

---

---

---




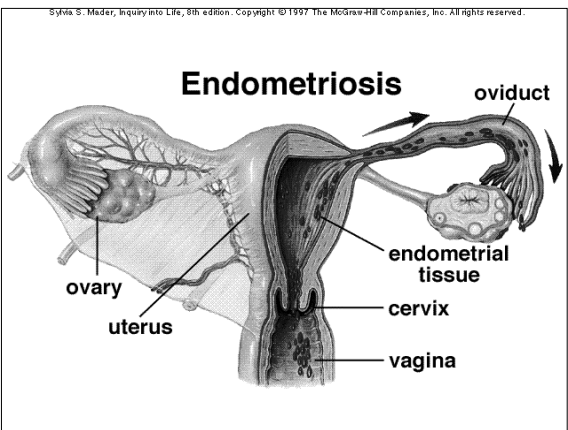

---

---

---

---

---

---

---

---

---

---




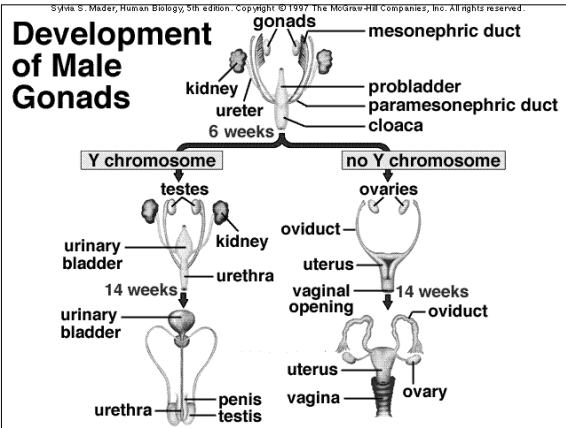

---

---

---

---

---

---

---

---




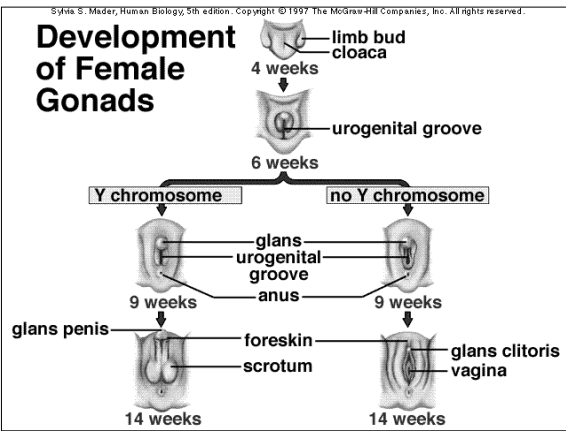

---

---

---

---

---

---

---

---

The End.

---

---

---

---

---

---

---

---